Photoclinic

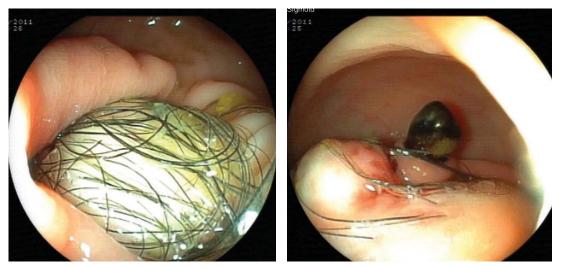

Figure 1. Colonoscopic views of the mass in the rectum.

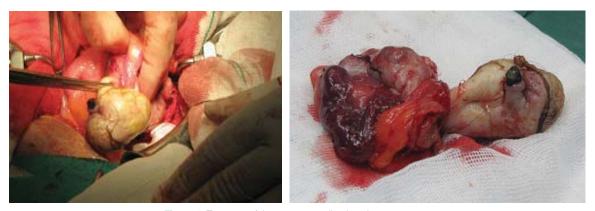

Figure 2. Teratoma of the ovary extending into the rectum.

Cite this article as: Rahmati A, Shakeri R, Aminimoghaddam S, Ajhdarkosh H. Photoclinic. Arch Iran Med. 2013; 16(11): 691-692

A 29-year-old woman was admitted to the hospital with a history of emergence of hair from her anus without pain, melena, or bleeding. Recently, the diameter of her feces had been decreased and she reported a feeling of fullness of her rectum. She has been referred to a gastroenterologist and underwent a colonoscopy

E-mail: ajdarkosh1345@yahoo.com.

Accepted for publication: 2 October 2013

which showed a mass including hair and tooth-like structure (Figure 1). The patient underwent endsonography (EUS) which reported a large mixed echoic lesion with cystic components at 10 - 18 cm from the anal verge. Ultrasonography also reported a 4 cm in diameter cyst in the right ovary with calcification in its thick wall; the cyst was simple and without septation. Computed tomography (CT) scan revealed a mild dilatation in the calyx and throughout the right ureter which seemed to be the compressive effect of a mass on the right ureter. There was a hypoechoic mass with two calcified zones, 4 cm in diameter, in the right pelvic.

What is your diagnosis? See the next page

Atieh Rahmati MD¹, Ramin Shakeri MD¹, Soheila Aminimoghaddam MD², Hossein Ajhdarkosh MD $^{\rm 3}$

Author's affiliations: ¹Digestive Oncology Research Center, Digestive Disease Research Institute, Tehran University of Medical Sciences, Tehran, Iran, ²Gynecology- Oncology Department, Firoozgar Hospital, Iran University of Medical Sciences, Tehran, Iran, ³Gastrointestinal and Liver Disease Research Center, Iran University of Medical Sciences, Tehran, Iran.

[•]Corresponding author and reprints: Hossein Ajhdarkosh MD, Gastrointestinal and Liver Disease Research Center, Firoozgar Hospital, Iran University of Medical Sciences, Tehran, Iran. Tel: +989123189576,

Photoclinic Diagnosis:

Teratoma of the Ovary Extending into the Rectum

There is a limited number of reported cases of ovarian teratoma with invasion to the rectum.¹⁻⁵ The tumor is usually benign and can be diagnosed by routine colonoscopy followed by histologic confirmation. The tumor can present with abdominal pain, bleeding, or obstruction-like syndromes. Although it is rare, but considering it in the differential diagnosis of rectal tumors can be useful. For this patients, a laparatomy was done and a left ovarian teratoma with adhesions to the rectosigmoid was detected. A right ovarian cystectomy and a left ovarian salpingo-oophorectomy with partial colectomy in the rectosigmoid region was performed (Figure 2). The pathology report revealed a moderately-defined mass attached to the ovary. The tumor was coated with a hairy layer similar to skin and a heterogeneous appearance due to fatty tissue with well-formed tooth and cystic area with gelatinous material. The diagnosis was mature keratotic squamous epithelium, compatible with teratoma protruding into the rectum.

References

- Wichremasinghe D, Samarasekera D. A benign teratoma of the ovary fistulating into the rectum. Ceylon Medical Journal. 2010; 55: 133.
- Arias-Garzon W, Ramirez-Durini L, Lugo-Soria P, Salgado-Macías N. Solid mature ovarian teratoma with intrarectal protusion: case report. Cirugia Y Cirujanos. 2009; 77: 403.
- Farkouh E, Allard M, Paquin JG. Benign Solid Teratoma of the Ovary with Rupture into the Rectum. Canadian Journal of Surgery. 1982; 25: 77 – 78.
- Sasaki H, Nagasako K, Harada M, Kobayashi S, Uetake K. Benign Cystic Teratoma of the Ovary with Rupture into the Rectum - Report of a Unique Rectal Tumor. Diseases of the Colon & Rectum. 1979; 22: 248 – 251.
- Bacon HE, Eisenberg SW. Ovarian Dermoid Perforating the Rectum in a Child - Excision by Abdominoperineal Proctosigmoidectomy. Annals of Surgery. 1951; 133: 408 – 412.