# Successful Treatment of Chronic Myelogenic Leukemia (CML) with Imatinib after Renal Transplantation

Ali Eishei Oskuei MD<sup>1</sup>, Khadijeh Makhdoomi MD<sup>2</sup>, Saeed Abkhiz MD<sup>3</sup>, Sara Vossoghian MD<sup>4</sup>, Mohsen Farrokhpour MD<sup>4</sup>

#### Abstract

Chronic Myelogenic Leukemia (CML) is a rare malignant disorder after solid organ transplantation, especially in renal transplant recipients. Imatinib Mesylate is currently approved as first line treatment of CML. Most reports on CML are from kidney recipients who received azathioprine in combination with cyclosporine and prednisolone as immunosuppressive therapy. We report a case with CML who was treated with Mycophenolate Mofetil.

Keywords: Chronic myelogenic leukemia, imatinib, renal transplant

Cite this article as: Eishei Oskuei A, Makhdoomi K, Vossoghian S, Farrokhpour M. Successful treatment of chronic myelogenic leukemia (CML) with Imatinib after renal transplantation. Arch Iran Med. 2014; 17(5): 388 – 390.

# Introduction

Alignancies are late complications of organ transplantation. The overall incidence of cancer in patients who undergo transplantation ranges between 4% and 18%. After cancer of the skin, lymphoproliferative disorders are amongst the most common of these malignancies following renal transplantation. Hodgkin's lymphoma, myeloma and acute leukemia of lymphoid and myeloid cells occur at a much lower frequency. Occurrence of CML is rare after organ transplantation.<sup>1,2</sup> The known mechanism of occurrence of malignancy after transplantation is immunosurveillance due to chronic immunosuppression and direct tumorogenic effect of immunosuppressive drugs. Little is known about risk factors of myeloproliferative disorders secondary to renal transplantation.<sup>3</sup> Imatinib mesylate, a potent inhibitor of BCR- ABL protein tyrosine kinase, is effective as the first line treatment of CML.<sup>4</sup>

### **Case Report**

A 61 year old man with ESRD due to essential hypertension received kidney transplant after 9 months of hemodialysis from an unrelated living donor 3 years ago. The induction regimen consisted of cyclosporine 6 mg/Kg body weight and mycophenolate mofetil 2000 mg daily in addition to three courses of methylprednisolone 1000 mg daily that was followed by prednisolone 1 mg/ Kg body weight daily. He did not receive any blood preparation during hemodialysis and after transplantation. The patient was discharged on day 17 after transplantation without any complications and a creatinine level of 1.6 mg/dL. In the first 2 years after transplantation, the immunosuppressive drugs were tapered gradually. The first increase in white blood cell count to 40,000/

Authors' affiliations: <sup>1</sup>Associate Professor of Hematology & Oncology, Uromia University of Medical Sciences, Iran, <sup>2</sup>Associate Professor of Nephrology, Nephrology and Kidney Transplant Research Center, Uromia, Iran, <sup>3</sup>Assistant professor of Nephrology, Uromia University of Medical Sciences, Uromia, Iran <sup>4</sup>Resident of Internal Medicine, Uromia University of Medical Sciences, Iran. •Corresponding author and reprints: Khadijeh Makhdoomi MD, Nephrology and Kidney Transplant Research Center, Uromia, Iran. E-mail:Makhdoomikhadijeh@yahoo.com.

Accepted for publication: 27 February 2014

mm<sup>3</sup> emerged 26 months after transplantation when the patient was on cyclosporine 200 mg daily (2.2 mg/Kg body weight), mycophenolate mofetil(MMF) 2 g daily, and prednisolone 5 mg daily. The white blood cell count increased to 59,000/mm<sup>3</sup> on a subsequent laboratory test. Differentiation of white blood cells was normal. The patient did not have organomegaly or peripheral lymphadenopathy. Bone marrow aspiration was done by an oncologist and the diagnosis of CML was confirmed. Philadelphia chromosome was positive on cytogenetic study performed by a specialist in genetics. Treatment was initiated with Imatinib mesylate (200 mg daily). Creatinine was elevated to 3.4 mg/dL with initiation of therapy, as a result of drug interaction between cyclosporine and imatinib, both affecting P450 enzyme, CYP3A4. CSA level was 244µg/mL at this time. After reducing the dose of cyclosporine to 75 mg twice daily (with CSA serum level of 232 µg/ml), creatinine fell to 2.8 mg/dL. Further lowering the dose of cyclosporine to 50 twice daily (with CSA serum level of 95 µg/ ml), creatinine fell lower to 1.1 mg/dL. During two months after initiation of Imatinib, the white blood count declined to 5,750 / mm3, the platelet count was normal and hemoglobin fell from 12 to 9.8 g/dL. After prescription of fer-folic three times daily, hemoglobin was corrected to 11.1 g/dL. The other laboratory tests, including blood sugar, thyroid function tests and liver function tests, were in normal range. EBV and CMV IgM levels measured by ELISA method were negative. At the time of this report, after 24 months of therapy with Imatinib Mesylate (Glevac Novartis) 200 mg daily with maintained use of immonusuppressive drugs including cyclosporine 50 mg twice daily, mycophenolate mofetil 1.5 gr daily and prednisolone 5 mg daily, the patient has good level of transplanted kidney function and his creatinine level is 1.03 mg/dL.

# Discussion

CML is a clonal disorder of hematopoietic stem cell manifesting with increased number of myeloid cell count. Reciprocal translocation between chromosomes 9 and 22 plays a central role in the pathogenesis of CML. Abelson (ABL) oncogene of chromosome 9, which encodes tyrosine kinase, is translocated in a specific re-

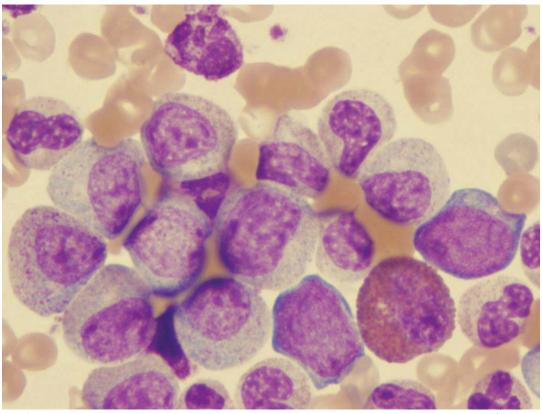

Figure 1. Peripheral blood smear with hyperleukocytosis, absolute basophillia, eosiniphillia and less than 5% blast

Table1. Evaluation of hematological and chemical laboratory data after renal transplantation

|   | Ũ    |      | ,     |       |      |      |      |      |
|---|------|------|-------|-------|------|------|------|------|
| Time after transplantation (months)               | 12   | 24   | 26    | 27    | 28   | 30   | 40   | 50   |
| Time after Imatanib Initiation (months)           |      |      | 0     | 1     | 2    | 4    | 14   | 24   |
| WBC (per mm <sup>3</sup> )                        | 4500 | 5350 | 40000 | 59000 | 5750 | 8700 | 6300 | 7500 |
| PMN (%)   | 65   | 63   | 58    | 60    | 59   | 57   | 61   | 60   |
| Hb (g/dL)   | 11.8 | 12.1 | 12    | 9.8   | 10   | 11.1 | 12.3 | 12.5 |
| Platelets (×10 <sup>3</sup> per mm <sup>3</sup> ) | 193  | 185  | 162   | 198   | 176  | 205  | 218  | 188  |
| Creatinine (mg/dL)                                | 1.3  | 1.12 | 1.4   | 3.4   | 2.2  | 1.1  | 1.09 | 1.03 |
| FBS (mg/dL)                                       | 98   | 103  | 87    | 100   | 102  | 88   | 93   | 95   |
| CsA dose (mg/Kg/day)                              | 2.6  | 2.2  | 2.2   | 2.2   | 1.7  | 1.14 | 1.1  | 1.1  |
| $T_0$ CsA level (µg/mL)                           |      |      |       | 244   | 232  | 95   |      |      |
| ABL- BCR  |      |      | +     |       |      |      |      |      |

gion of chromosome 22 named Break pan Cluster Region (BCR). The product of this 9:22 translocation [t(9;22)] is known as the Philadelphia chromosome. A fusion gene ABL-BCR is produced that encodes a deregulated tyrosine kinase resulting in manifestations of CML.<sup>5,6,7</sup>

Understanding the molecular pathogenesis of CML has improved therapy options for this disorder. Treatment of CML is based on inhibition of BCR-ABL oncogene expression, inhibition of other genes important to pathogenesis of CML, inhibition of BCR-ABL protein function and finally, immunomodulation.<sup>8</sup>

Imatinib mesylate is a potent inhibitor of ABL-BCR protein tyrosine kinase encoded by the Philadelphia chromosome that has been proved to be effective as first line treatment of CML. The goal of treatment with Imatinib is to achieve not only the cytogenetic but also complete molecular remission. Complete molecular remission is defined as the state when the level of ABL-BCR is undetectable by quantitative polymerase chain reaction (PCR).<sup>9,10</sup>

According to reports in the past 35 years, 25 cases of CML have occurred after organ transplantation. Of these, 13 have developed

in renal transplant recipients who were under treatment with cyclosporine, azathioprine and prednisolone.<sup>11</sup> To our knowledge, this is one of the rare reports of occurrence of CML in a renal transplant recipient under treatment with mycophenolate mofetil. Most patients with CML after transplantation have been over 55 years of age, similar to our patient. We evaluated remission in our patient by clinical improvement and blood cell counts only and a second cytogenetic study was not performed.

# Acknowledgment

We thank Dr. Akbari for his cooperation in genetic study.

#### References

- Cole WH. The increase in immunosuppression and its role in the development of malignant lesion. J Surg Oncol. 1985; 30: 139 – 144.
- Penn I. Posttransplant malignancies. *Transplant Proc.* 1999; 31: 1260
  1262.
- 3. Sbenghe MM, Florea AD, Mather P, Gitelson E. Chronic Myeloid

Leukemia following Heart transplantation and Immunosuppression with Tacrolimus. *Clinical Advances in Hem & Oncol.* 2011; **9(8):** 623 – 627.

8.

- Goldman JM, Melo JV. Targeting the BCR-ABL tyrosine kinase in chronic myeloid leukemia. N Engl J Med. 2001; 344: 1084 – 1086.
- Coutre Pl, Schwarz M, Daniel P, Drken B. Post-Transplantation Chronic Myeloid Leukemia. *Clinical Advances in Hem & Oncol.* 2011; 9(8): 627 – 629.
- Castillo-Rama M, Grande C, Martínez-Sánchez P, Olavarria E, Marín D, Paz-Artal E, et al. Molecular remission of chronic myeloid leukaemia in a patient with hepatitis and a second kidney transplant. *Nefrología*. 2009; **29(6)**: 604 – 660.
- Thierry A, Dreyfus B, Bridoux F, Abou Ayache R, Milin S, Guilhot F, et al. Long-term molecular efficacy and safety of imatinib in a patient

with chronic myeloid leukaemia after renal transplantation. *Nephrol Dial Transplant*. 2007; **22:** 1791 – 1792.

Jahagirdar BN, Miller JS, Shet A, Verfaillie CM. Novel therapies for chronic myelogenous leukemia. Exp Hematol. 2001; **29(5):** 543 – 556.

- Jiang Q, Xu LP, Liu DH, Liu KY, Chen SS, Jiang B, et al. Transplantation for patients with chronic myelogenous leukemia in the Imatinib mesylate versus allogeneic hematopoietic stem cell accelerated phase. *BLOOD*. 2011; **117**(11): 3032 – 3040.
- Abraham Jacob L, Bapsy PP, Govindbabu K. Imatinib Mesylate in Newly Diagnosed Patients of Chronic Myeloid Leukemia. *Indian Journal of Medical & Pediatrics Oncology*. 2007; 28(1): 604 – 607.
- le Coutre P, Schwarz M, Daniel P, Drken B. Post-Transplantation Chronic Myeloid Leukemia. *Clinical Advances in Hematology & Oncology*. 2011; 9(8): 627 – 629.