## **Photoclinic**

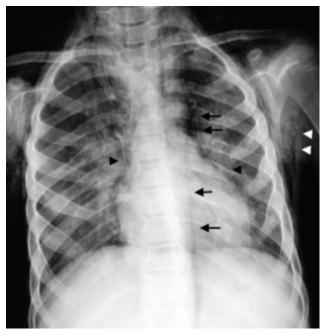

**Figure 1.**The chest X-ray shows diffuse subcutaneous emphysema (white arrowhead), pneumothorax (white arrow), pneumomediastinum (black arrow), and pneumopericardium (black arrowhead).

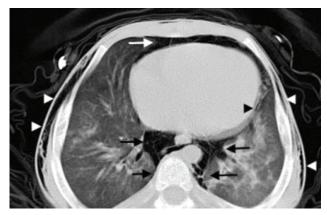

Figure 2. Same findings are shown in chest CT scan; diffuse subcutaneous emphysema (white arrowhead), pneumothorax (white arrow), pneumomediastinum (black arrow), and pneumopericardium (black arrowhead).

Cite this article as: Sotoude H, Daneshbod Y, Mirfazaelian H. Photoclinic. Arch Iran Med. 2014; 17(10): 729 - 730.

An 11-year-old boy was presented to the emergency department with history of skin lesions for 2 months as well as mild dyspnea, and recent progressive neck swelling. The patient was a known case of major thalassemia who had undergone hematopoietic stem cell transplantation (HSCT) eight months before and was on immunosuppressive therapy. On physical examination, he was lethargic with normal vital signs. There were several scat-

tered brownish macules over his skin. On palpation, there was diffuse crepitaion all over his chest, neck, and upper abdomen. In a laboratory study, there was normocytic normochromic anemia and increased lactate dehydrogenase (300 IU/L). A chest X-ray (Figure 1) and computed tomography (CT) scan (Figure 2) were performed.

Hamed Sotoude MD¹, Yahya Daneshbod MD², Hadi Mirfazaelian MD¹ Authors' affiliations: ¹Department of Emergency Medicine, Tehran University of Medical Sciences, Tehran, Iran. ²Dr. Daneshbod Pathology Laboratory, Shiraz, Iran.

•Corresponding author and reprints: Hadi Mirfazaelian MD, Department of Emergency Medicine, Tehran University of Medical Sciences,

Tehran, Iran. Tel: +98-912-34-92-711, E-mail: H-mirfazaelian@razi.tums.ac.ir Accepted for publication: 21 May 2014

What is your diagnosis? See the next page for your diagnosis.

## **Photoclinic Diagnosis:**

## **Thoracic Air-Leak Syndrome**

The X-ray and CT scan showed diffuse subcutaneous emphysema (white arrowhead), pneumothorax (white arrow), pneumomediastinum (black arrow), and pneumopericardium (black arrowhead). The diagnosis of thoracic air-leak syndrome (TALS) due to chronic graft versus host disease (cGVHD) was made. Although a pulmonary complication in cGVHD is a common condition, TALS is encountered rarely. TALS complicates less than 3% of HSCT patients and mostly caused by bronchiolitis obliterans syndrome (BOS). In most cases, blunt alveolar rupture (even due to trivial trauma, such as coughing), initially leads to pulmonary interstitial emphysema and then dissecting retrogradely along the perivascular sheaths into the hilum (Macklin effect).<sup>2</sup> Spontaneous pneumothorax is the most common presentation, which is followed by other conditions such as subcutaneous emphysema, pneumomediastinum, and pneumopericardium. It cannot be treated easily and considered as a poor prognostic indicator.<sup>3</sup> The patient was referred to oncology ward, but unfortunately was deteriorated and died few days later due to sepsis.

## References

- Kumar S, Tefferi A. Spontaneous pneumomediastinum and subcutaneous emphysema complicating bronchiolitis obliterans after allogeneic bone marrow transplantation--case report and review of literature. Ann Hematol. 2001: 80: 430 - 435.
- Wintermark M, Schnyder P. The Macklin effect: a frequent etiology for pneumomediastinum in severe blunt chest trauma. Chest. 2001; 120: 543 – 547.
- Toubai T, Tanaka J, Kobayashi N, Honda T, Miura Y, Ogawa T, et al. Mediastinal emphysema and bilateral pneumothoraces with chronic GVHD in patients after allogeneic stem cell transplantation. Bone Marrow Transplant. 2004; 33: 1159 - 1163.