Photoclinic

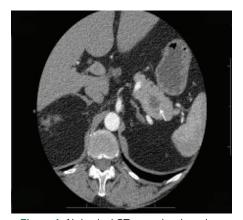

Figure 1. Abdominal CT scan showing a low attenuated cystic lesion in the pancreatic tail (arrow)

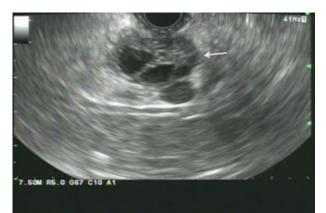

Figure 2. EUS image of the pancreas showing the solid-cystic mass lesion (arrow)

A 56-year-old man was incidentally found to have a 15 mm cystic lesion in the tail of the pancreas on CT scan. Two years later, the patient remained

Mehdi Mohamadnejad MD^{1,2}, Robert Emerson³, John DeWitt MD¹ **Authors' affiliations:** ¹Division of Gastroenterology and Hepatology, Indiana University School of Medicine, Indianapolis, IN, USA, ²Digestive Disease Research Center, Tehran University of Medical Sciences, Tehran, Iran, ³Department of Pathology, Indiana University School of Medicine, Indianapolis, IN, USA

•Corresponding author and reprint: John DeWitt MD, Division of Gastroenterology and Hepatology, Indiana University Medical Center, 550 North University Boulevard, Suite 4100, Indianapolis, IN, 46202 USA.

E-mail: jodewitt@iupui.edu

Accepted for publication: 21 July 2010

asymptomatic and follow-up CT revealed the lesion had increased to 20 mm in maximal diameter (Figure 1). Endoscopic ultrasound (EUS) was performed and demonstrated a 26×16 mm solid and cystic lesion with a well defined border in the tail of the pancreas (Figure 2).

> What is your diagnosis? See the page 446 for diagnosis.

Photoclinic Diagnosis:

Pancreatic Neuroendocrine Tumor

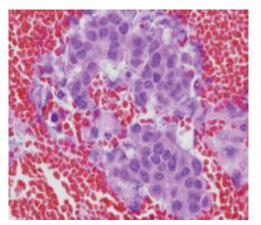

Figure 3. Hematoxylin and eosin staining of fine needle aspirate showing cohesive groups of plasmacytoid cells with round-tooval, mildly enlarged nuclei with coarse chromatin (400×)

CUS-guided fine needle aspiration (EUS-FNA) of the pancreatic lesion was performed. Cytology showed cohesive groups of plasmacytoid cells with round-to-oval, mildly enlarged nuclei with coarse chromatin (Figure 3). Immunocytochemical staining revealed strong cytoplasmic synaptophysin immunoreactivity (Figure 4). The cells were also positive for chromogranin on immunocytochemistry. These findings are consistent with pancreatic neuroendocrine tumor. The patient was referred for surgical resection of the tumor.

In this patient, the lesion appeared to be a pancreatic cyst on CT scan; however, EUS revealed it to be a mixed solid and cystic mass. The main differential diagnosis of mixed solid and cystic pancreatic masses may include: neuroendocrine tumors, solid pseudopapillary tumors, mucinous pancreatic tumors with possible malignant degeneration, microcystic serous cystadenomas, and ductal adenocarcinomas with cystic degeneration. Immunochemistry staining for synaptophysin and chromogranin in this

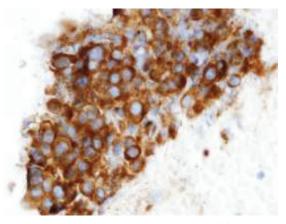

Figure 4. Immunocytochemical staining of fine needle aspirate showing diffuse strong cytoplasmic synaptophysin immunoreactivity (400×)

patient confirmed a neuroendocrine origin. About 10% of pancreatic neuroendocrine tumors may have cystic component on EUS.^{1,2}

EUS and EUS-FNA are important diagnostic tools for evaluation of incidentally found pancreatic lesions. Many incidentally found pancreatic cystic lesions may be followed by periodic imaging. Neuroendocrine pancreatic tumors are premalignant lesions and therefore are removed by surgical resection when possible.

Reference

- Pais SA, Al-Haddad M, Mohamadnejad M, Leblanc JK, Sherman S, McHenry L, et al. EUS for pancreatic neuroendocrine tumors: a single-center, 11-year experience. *Gastrointest Endosc.* 2010; **71:** 1185 – 1193.
- Kongkam P, Al-Haddad M, Attasaranya S, O'Neil J, Pais S, Sherman S, et al. EUS and clinical characteristics of cystic pancreatic neuroendocrine tumors. *Endoscopy*. 2008; 40: 602 – 605.